

## Pressure Ulcer

- Male aged 61 years
- Pressure ulcer of sacrum caused by immobilization due to paraplegia (Figure 1)
- Wound revisions were done several times until August 2002, when Abilar 10% Resin Salve treatment was initiated. Salve was applied once a day



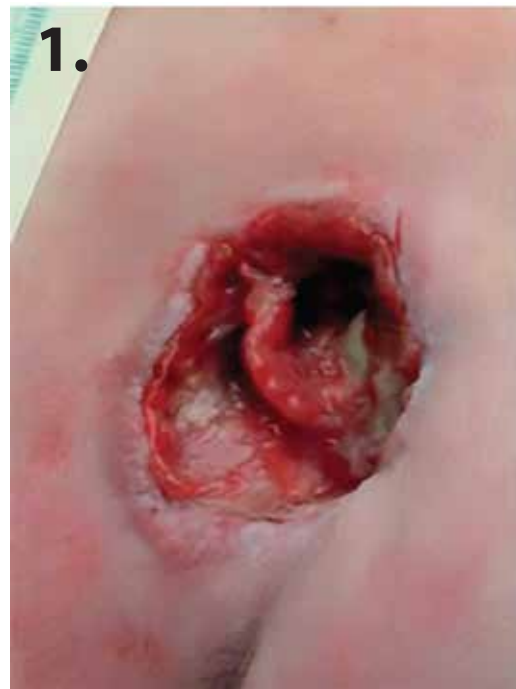

- The ulcer was completely healed after 7 months of Abilar 10% Resin Salve treatment (Figure 2)

